DR BANDA PRAKASH

07/09/2020 09:54:57

65 Years

Male

SRINIVASA HEART CENTRE,HNK,WGL.

Rate	80
RR	750
PR	142
QRSD	86
QT	399
QTcB	461
QTcF	439
--AXIS--	
P	48
QRS	6
T	118

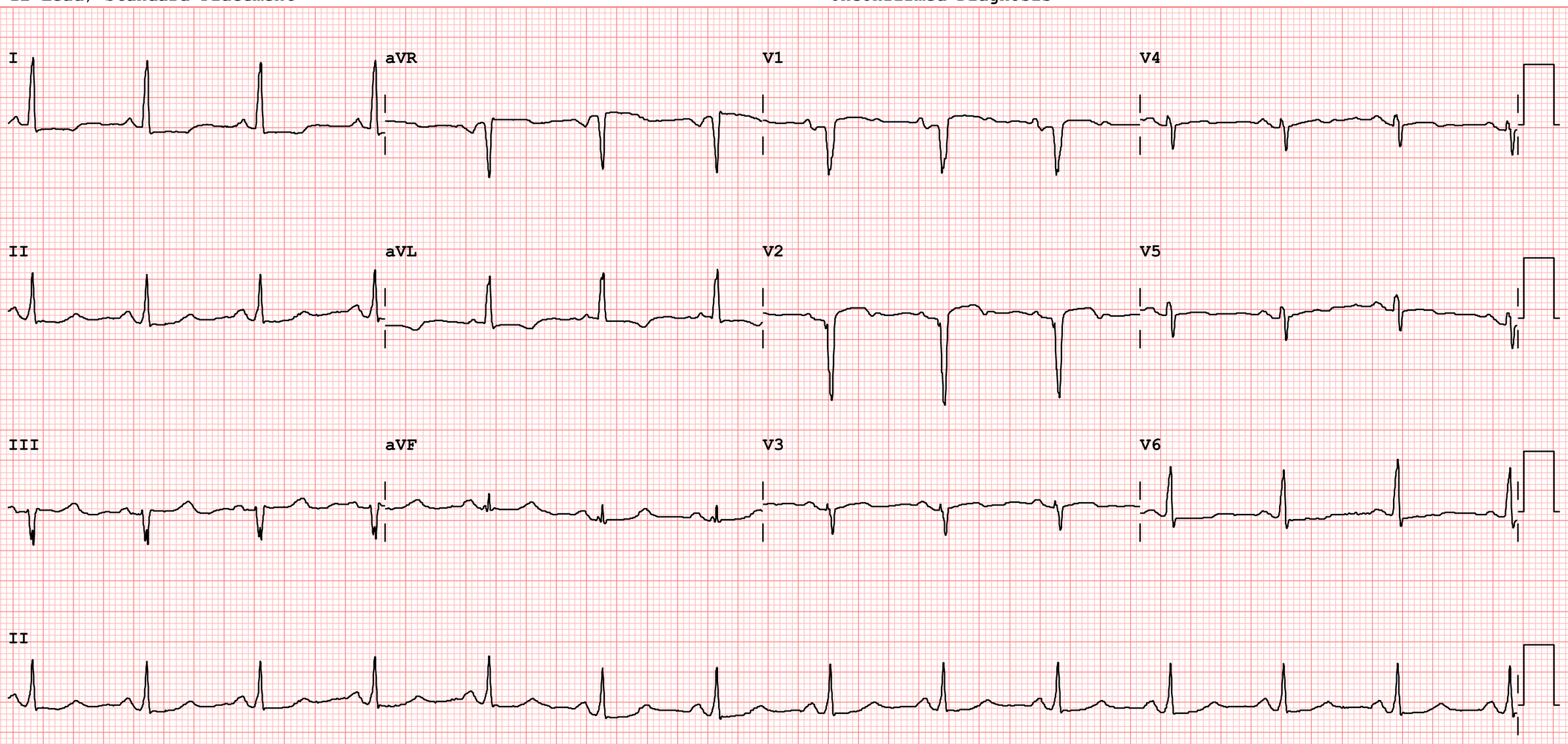
. SINUS RHYTHM.....normal P axis, V-rate 50- 99

. PROBABLE ANTEROSEPTAL INFARCT, RECENT.....Q, ST>0.15mV, T neg, V1-V2

- ABNORMAL ECG -

12 Lead; Standard Placement

Unconfirmed Diagnosis



Device:

Speed: 25 mm/sec

Limb: 10 mm/mV

Chest: 10.0 mm/mV

F 60~ 0.15-150 Hz

100B CL

P?